



# HHS Public Access

Author manuscript

Retina. Author manuscript; available in PMC 2015 November 01.

Published in final edited form as:

Retina. 2015 November ; 35(11): 2204–2211. doi:10.1097/IAE.0000000000000867.

## Detection of non-exudative choroidal neovascularization in age-related macular degeneration with optical coherence tomography angiography

Neal V. Palejwala, Yali Jia, Simon S. Gao, Liang Liu, Christina J. Flaxel, Thomas S. Hwang, Andreas K. Lauer, David J. Wilson, David Huang, and Steven T. Bailey

Casey Eye Institute, Oregon Health and Science University, 3375 SW Terwilliger Blvd, Portland, OR 97239

### Keywords

Age-related macular degeneration; Choroidal neovascularization; Diagnostic retinal imaging; Optical coherence tomography angiography

### Introduction

Age-related macular degeneration (AMD) is the leading cause of irreversible vision loss in the United States in the 65 and older age group. Neovascular AMD accounts for approximately 15% of AMD cases and makes up the majority of cases with vision loss.<sup>1</sup> Choroidal neovascularization (CNV) in the fellow eye is an established risk factor for the development of neovascularization with an annual incidence ranging between 4–19%.<sup>2–4</sup> With advancements in diagnostic imaging, screening this population for early detection of CNV is becoming increasingly important as it may have both therapeutic and prognostic implications.

Structural optical coherence tomography (OCT) is used routinely to detect and monitor exudative changes in neovascular AMD.<sup>5</sup> *En face* spectral-domain (SD) OCT has demonstrated vascular structure within pigment epithelial detachment (PED).<sup>6</sup> However, the ability to discriminate pathologic CNV from choroidal vasculature, fibrotic PEDs, and fibrinous material is limited.<sup>7</sup> Invasive dye based angiography with either fluorescein angiography (FA) or indocyanine green angiography (ICGA) remains the gold standard to diagnose CNV.<sup>8</sup>

Recently, OCT angiography methods have been developed providing non-invasive 3D angiograms of retinal and choroidal blood vessels. We recently developed the split-spectrum amplitude-decorrelation angiography (SSADA) algorithm that detects motion within the blood vessel lumen by measuring the variation in reflected OCT signal amplitude between

### Conflict of Interest Disclosures

Oregon Health & Science University (OHSU), Yali Jia, and David Huang have a significant financial interest in Optovue, Inc., a company that may have a commercial interest in the results of this research and technology. These potential conflicts of interest have been reviewed and managed by OHSU. Other authors do not have financial interest in the subject of this article.

consecutive cross-sectional B-scans. Improved image quality is achieved by splitting the OCT signal into multiple spectral bands, increasing the signal to noise ratio.<sup>9–11</sup> The SSADA algorithm enabled high quality and relatively wide-field OCT angiography using speeds available on a commercial retinal OCT system.<sup>12</sup>

Detection of CNV in neovascular AMD with SSADA has been demonstrated with both a high-speed prototype swept-source OCT and a commercially available SD-OCT.<sup>13,14</sup> OCT angiography is noninvasive and allows for rapid image acquisition making it potentially useful to screen eyes at risk for CNV. We recently designed and implemented a longitudinal study using OCT angiography to screen eyes with high risk for developing advanced AMD based on having exudative AMD in the fellow eye, as well as drusen and pigmentary changes, which were well recognized risk factors from AREDS.<sup>1</sup> In this manuscript, we report findings from our baseline screening visit and describe two cases of clinically silent CNV detected with OCT angiography.

## Methods

Study participants were recruited from the retina clinics at the Casey Eye Institute (Oregon Health and Science University, Portland, OR) from September 2014 to May 2015. They were enrolled in a longitudinal study of three-year duration after informed consent was obtained in accordance with the Institutional Review Board of the Oregon Health and Science University. OCT angiography is an off-label use of the RTVue-XR Avanti OCT system (Optovue, Inc., Fremont, CA). In this manuscript, results from the baseline screening are reported. Study participants were required to have exudative neovascular AMD in one eye and non-exudative AMD in the other eye documented by both drusen and retinal pigment epithelial (RPE) changes. Visual acuity, dilated fundus examination, structural SD-OCT (Spectralis, Heidelberg Engineering, Germany), and OCT angiography scans were obtained at baseline and at subsequent six month intervals. The exclusion criteria for the non-exudative AMD eye included visual acuity worse than 20/200 using the early treatment in diabetic retinopathy study chart, presence of sub-retinal hemorrhage or lipid exudate on clinical examination, and presence of sub-retinal fluid/intra-retinal fluid (SRF/IRF) on SD-OCT. In the event CNV is detected by OCT angiography but is not detectable on dilated fundus examination and SD-OCT, then management and further ancillary testing including FA is at the discretion of the treating physician. Follow-up OCT angiography scans were obtained at subsequent routine follow-up visits to monitor the natural history of the non-exudative CNV lesion.

OCT angiography was performed with the RTVue-XR Avanti (Optovue, Inc., Fremont, CA), which is a 70 kHz SD-OCT system with a spectrum centered at 840 nm wavelength and an axial resolution of 5  $\mu\text{m}$  full-width-half-maximum in tissue. Two OCT angiography scans were collected at each visit. Each OCT angiography scan consists of one volumetric horizontal priority (x-fast) and one volumetric vertical priority (y-fast) raster scan. For each volumetric scan, there are 304 A-scans per B-scan, and two consecutive B-scans at 304 locations. Flow is detected using the SSADA algorithm. Briefly, SSADA goes pixel by pixel and assesses the OCT reflectance variation between the two consecutive B-scans at each location via decorrelation to differentiate between flow (high decorrelation) and static tissue

(low decorrelation). Split-spectrum processing is used to improve the signal-to-noise ratio of flow detection. To correct for motion artifacts, the contained software registered and merged the x-fast and y-fast scans.<sup>15</sup>

*En face* view of tissue structure was generated by mean reflectance intensity projection. *En face* OCT angiograms were generated by maximum decorrelation (flow) projection in the following slabs: (1) the inner retina from the ILM to the outer plexiform layer (OPL); (2) the outer retina/sub-RPE the outer boundary of OPL to Bruch's membrane (BM); and (3) the choriocapillaris 10–20  $\mu\text{m}$  below BM.

Two experienced graders (SSG and NVP) examined the OCT angiograms while masked to the identity, diagnosis, and scan date. The two graders had cumulatively reviewed over 150 OCT angiograms prior to the study. *En face* images were presented to graders on Powerpoint (Microsoft®, Seattle, WA) slides. Each case included an *en face* OCT image of the RPE layer to identify any irregularities in the reflectance pattern, in addition to segmented *en face* OCT angiograms at each of the levels described above were reviewed. The graders looked for abnormal vascular complexes within the outer retinal/sub-RPE slab. To mitigate the potential confounding effects of inner retinal vasculature projection artifacts onto the RPE, the graders also examine the *en face* angiogram of the outer retinal/sub-RPE slab with the inner retinal projection artifacts subtracted by automated image processing. Because CNV projects onto the choriocapillaris slabs underneath, the choriocapillaris slabs were included for the graders to review. For a case to be graded as a candidate CNV, a vascular network had to be present in both the outer retina/sub-RPE slab and may or may not be present in the choriocapillaris slab. Examples of images available to graders are shown in Figure 1. If graders did not agree, then an additional grader (YJ) served as a tie-breaker. For those cases identified as having CNV detected with OCT angiography, two investigators (STB, NVP) reviewed structural SD-OCT images to confirm the absence of IRF/SRF and reviewed FA to confirm the absence of leakage.

If a scan was graded as a candidate CNV, the grader then reviewed composite gray-scale cross-sectional structural images with color flow overlay to determine whether the CNV was below or above RPE and classify it as type I or type II CNV accordingly. In addition, the grader decided whether CNV area could be calculated based on the signal strength index (SSI, calculated by the scanning software) of the scan and observed residual motion artifacts. If the scan was deemed good quality (SSI > 50 and few residual artifacts), the grader would then contour the CNV in the choriocapillaris angiogram using custom software written in Matlab (Mathworks, Natick, MA). CNV area was calculated based on a binary image of the contoured area. Pixels within the CNV contour area with decorrelation (flow) values above a threshold of 0.069 were summed to provide the CNV area. The CNV area represents the total area of vessels with active blood flow within the CNV network. The threshold was set such that it minimized the smaller vessel projection artifacts while maintaining the vascular shape of the observed CNV. To create composite *en face* angiograms of the inner retina and CNV, the inner retina angiogram (purple) was overlaid on the contoured CNV (yellow).

At each visit, two OCT angiography scans were obtained and two graders with previous experience (20 cases and 10 cases respectively) independently counterchecked the CNV on both OCT angiography scans provided the quality criteria was satisfied. To assess for within-visit repeatability and between-grader reproducibility, the intra-class correlation and coefficient of variation was calculated using SPSS 20 (IBM, Armonk, NY).

## Results

Thirty-four consecutive study participants were enrolled, of which 53% were female and the mean age was 79 years (range 57–89 with standard deviation of 8 years). Mean ETDRS visual acuity was 20/25 (79 letters).

Two participants were excluded from this analysis due to poor image quality in the study eye. In one case, posterior subcapsular cataract produced shadow artifact, and in the other, poor fixation due to center involving geographic atrophy resulted in excessive motion artifact.

Both graders reviewed images independently and were in agreement in all cases. Thirty of the 32 study eyes were found to have no CNV present at the baseline visit. Figure 1 provides representative OCT angiograms of an eye without CNV. Two eyes were identified to have a vascular network in the outer retinal/sub-RPE OCT angiogram consistent with a CNV. Further details of these two cases are reported below. At baseline, the rate of non-exudative CNV detected with OCT angiography in this series was 2 out of 32 eyes, or 6.25%.

Twenty-eight participants were receiving intravitreal anti-vascular endothelial growth factor agents in their fellow eye for treatment of exudative neovascular AMD: 35% bevacizumab, 11% ranibizumab, and 35% aflibercept.

### CNV flow area repeatability and between-grader reproducibility

Between-grader reproducibility was assessed by pooling CNV area measurements from 15 scans from the 2 cases of non-exudative CNV. The coefficient of variation (CV) was 9.4% and the intraclass correlation (ICC) was 0.92. Within-visit repeatability was assessed in the 5 visits with 2 gradable scans. The CV was 3.3% and 6.6% for the two graders, and the pooled CV was 5.2%. The ICC was 0.99 and 0.91 for the two graders, and the pooled ICC was 0.96. There were 2 scans that were not graded due to low SSI and 3 scans not graded due to severe residual motion artifacts.

### Case Descriptions

**Case #1**—An 88 year old Caucasian female presented with reduced vision in her right eye secondary to exudative neovascular AMD. ETDRS visual acuity measured 20/125 and 20/25 in the right and left eye, respectively. Fundus examination revealed bilateral drusen and pigmentary changes with perifoveal geographic atrophy in the left macula (Figure 2A). In the left eye, FA done one month prior to OCT angiography did not show any evidence of fluorescein leakage (Figure 2B,C). OCT angiography revealed a small vascular network in the outer retinal/sub-RPE slab nasal to the area of geographic atrophy. (Figure 2F). CNV projection artifact was visible on the choriocapillaris slab as well (Figure 2G). Color-coded

cross-sectional OCT angiograms combined with structural OCT localized the vascular network within a PED between RPE and Bruch's membrane, consistent with a type 1 CNV (Figure 2H). Color composite *en face* OCT angiogram localizes CNV to the nasal macula (Figure 2I). The patient has yet to return for follow-up to obtain serial images.

**Case #2**—A Caucasian male in his late 60s presented with vision loss in the right eye secondary to exudative neovascular AMD. ETDRS visual acuity measured 20/50 and 20/32 in his right and left eye, respectively. Fundus examination revealed bilateral drusen and pigmentary changes in the macula in both eyes (Figure 3A).

The left eye did not show any CNV on FA (no leakage) and lacked SRF/IRF on OCT (Figure 3B,C,H). However, *en face* OCT angiograms revealed a vascular network in the outer retinal/sub-RPE slab (Figure 3F). The projection of the same CNV pattern was confirmed in the choriocapillaris angiogram (Figure 3G). Cross-sectional OCT angiogram localized the vascular network between RPE and Bruch's membrane consistent with type 1 CNV (Figure 3H). Color composite *en face* OCT angiograms showed the CNV was just inferior to the fovea (Figure 3I).

The left eye did not receive treatment and was monitored over 8 months with serial OCT angiograms. The average CNV flow area was  $0.2 \pm 0.02 \text{ mm}^2$  at baseline and increased to  $0.24 \pm 0.01 \text{ mm}^2$  at last follow up (Figure 4A–D). This 20% increase in CNV flow area was significantly greater than the intra-visit repeatability of 5.2%, suggesting observed growth is real. Throughout follow-up, there was no evidence of exudation on structural OCT (confirmed by STB and NVP). Repeat FA five months after baseline visit revealed no evidence of late leakage. Final visual acuity was 20/25.

The right eye was treated with intravitreal bevacizumab using a treat-and-extend strategy. The follow-up visit interval increased with each visit, starting with 6 weeks after baseline visit with subsequent visit intervals extending to 7 weeks, 9 weeks and 10 weeks, respectively. Structural OCT revealed resolution of SRF after the first treatment. The fluid returned at the last visit after the longest interval of 10 weeks. Serial OCT angiograms revealed fading of smaller peripheral CNV branches over time and a reduction in averaged CNV flow area from  $0.39 \pm 0.05 \text{ mm}^2$  at baseline to a nadir of  $0.34 \text{ mm}^2 \pm 0.03$  at the 3<sup>rd</sup> study visit (after a treatment interval of 7 weeks). This 12.8% reduction in CNV area was significant compared to the repeatability of 5.2%. However, the CNV area increased to  $0.37 \pm 0.02 \text{ mm}^2$  at last follow-up, after a treatment interval of 10 weeks (Figure 4E–I). Visual acuity continually improved over the course of treatment and was 20/32 at the last visit.

## Discussions

FA detects CNV by identifying the presence of leakage from incompetent vascular tissue, and therefore, by definition, CNV seen on FA must be an “exudative” lesion. OCT angiography detects CNV by the presence of abnormal pattern of vascular flow above Bruch's membrane and therefore it is possible to detect CNV that do not leak on FA. To our knowledge, this has not been demonstrated before.

We identified two cases of “non-exudative” CNV with OCT angiography. Both cases were type 1 CNV and neither had evidence of leakage on FA nor SRF/IRF on structural OCT. Histopathological studies showed CNV to be a growing network of vessels under the RPE or retina emerging through breaks in Bruch’s membrane.<sup>16</sup> Neovascular endothelial cells lack the barrier function of more developed endothelial cells and can leak fluid, lipid, proteins, and blood cells. FA utilizes this characteristic of CNV to help identify neovascular tissue. Dye leaking from these vessels accumulates in the sub-RPE or sub-retinal space and can be visualized during angiography. Similarly, structural OCT can be used to identify exudation from these vessels. A shortcoming of these imaging modalities is that they are primarily able to identify exudation from CNV rather than the CNV itself. OCT angiography is not dependent on the presence of vascular leakage, and is therefore able to detect both non-exudative and exudative CNV.

Non-exudative CNV has not been reported as a clinical entity, but does have precedence in the histological literature. In a post-mortem review of a 150 globes with a clinical diagnosis of intermediate AMD, Sarks<sup>17</sup> identified 17 eyes (11%) with histological evidence of new vessel proliferation. In our small case series of 32 eyes with no clinical signs of exudative AMD, we identified a 6.25% rate of CNV using OCT angiography. The absence of previous clinical reports on non-exudative CNV is likely due to the fact that there had not been a good way to identify these lesions by symptoms, clinical examination, FA, or structural OCT.

The relationship between exudative and non-exudative CNV is unknown. At this time, it is uncertain whether one is the predecessor of the other or if they are two separate clinical entities. Miller et al hypothesized that non-exudative CNV may be a mature form of CNV that has developed competent vessels. They correlated the ultrastructure of experimentally induced CNV with the degree of fluorescein leakage on FA. Leaking sub-retinal plexi contained fenestrated endothelial walls with intermediate inter-endothelial cell junctions. The non-leaking vessels maintained fenestrations but developed inter-endothelial tight junctions.<sup>18</sup> It is possible that non-exudative CNV in our cases detected with OCT angiography may have endothelial tight junctions resulting in an indolent CNV. Conversely, Gass hypothesized that the neovascular networks may initially have low flow with minimal or no exudation. As the CNV develops, flow may increase resulting in exudation.<sup>19</sup>

Longitudinal studies with OCT angiography may help answer the question regarding the natural history of non-exudative CNV. In our study, we were able to longitudinally follow one case of non-exudative CNV (Case 2) with OCT angiography over 8 months. During this time, the visual acuity remained stable and the CNV did not develop exudation on OCT. This absence of vision loss in this case contradicts the natural history of typical exudative CNV lesions associated with AMD which lead to advanced vision loss over time.<sup>20,21</sup> Some CNV behave in a benign manner, demonstrating minimal exudation or vision loss over several years. In fact, these have been hypothesized to be compensatory vessels which may play a protective role in the prevention of RPE atrophy.<sup>16,23</sup> In case 2, the non-exudative CNV behaved in an indolent fashion over 8 months. Currently we are not recommending treatment of asymptomatic non-exudative CNV detected with OCT angiography. Given this is the first and only case report with serial follow-up of non-exudative CNV detected with

OCT angiography, it is difficult to comment on the natural history of these lesions. Additionally, it is unknown if anti-VEGF treatment in the fellow eye could alter the natural history. Larger studies with longer follow-up are needed.

The quantitative metric of CNV area could be a useful tool to monitor non-exudative CNV growth over time and response to treatment in cases of exudative CNV. In this study, both graders underwent training for CNV area measurement, however grader I had more experience measuring CNV area, which may explain his higher ICC score of 0.99 compared to 0.91. In case 2, both graders independently identified reductions in CNV flow area in the right eye undergoing treatment at follow-up visit 2 and 3 which had the shortest inter-visit treatment interval. As treatment interval was extended both agreed CNV area increased, and at the last visit the SRF had returned as well. The repeatability and reproducibility of CNV area appeared adequate to detect clinically significant change in CNV area over time in both eyes. Recent reports have shown enlarging CNV area, determined with ICGA, can predict the development of SRF/IRF.[CITE] OCT angiography is a novel way to measure CNV area. Future study is needed to determine if OCT angiographic determined CNV area is comparable to ICGA and if change in CNV area can provide useful information for CNV management.

These cases support the use of OCT angiography in the screening of AMD patients with high risk of developing CNV. OCT angiography can detect both exudative<sup>13</sup> and non-exudative CNV. It is also less invasive than FA and takes less time.

## Conclusions

This small case series demonstrates the use of OCT angiography to detect non-exudative CNV not identifiable on FA and structural OCT. Further study is needed to determine the clinical significance of non-exudative CNV, including how often they convert to exudative CNV and at what point treatment may be warranted.

Traditionally, neovascular AMD and exudative AMD are interchangeable terms since they have identical characteristics on FA and structural OCT. Since OCT angiography can now identify non-exudative CNV, we propose that neovascular AMD now be divided into 2 varieties: exudative neovascular AMD (traditional entity) and non-exudative neovascular AMD (new entity).

## Acknowledgments

### Grant Information

This work was supported by NIH Grants R01EY024544, DP3 DK104397, R01EY023285, P30 EY010572, T32EY23211, Clinical and Translational Science Awards (UL1TR000128) and an unrestricted grant from Research to Prevent Blindness.

## References

1. Age-Related Eye Disease Study Research Group. Risk Factors Associated with Age-Related Macular Degeneration: A Case-control Study in the Age-Related Eye Disease Study: Age-Related

- Eye Disease Study Report Number 3. *Ophthalmology*. 2000; 107(12):2224–2232. [PubMed: 11097601]
2. Pieramici DJ, Bressler SB. Age-related macular degeneration and risk factors for the development of choroidal neovascularization in the fellow eye. *Curr Opin Ophthalmol*. 1998; 9:38–46. [PubMed: 10182098]
  3. Prentner JL, Rosenblatt BJ, Tolentino MJ, et al. CNVPT Research Group. Risk factors for choroidal neovascularization and vision loss in the fellow eye study of CNVPT. *Retina*. 2003; 23:307–314. [PubMed: 12824829]
  4. Barbazetto IA, Saroj N, Shapiro H, et al. Incidence of new choroidal neovascularization in fellow eyes of patients treated in the MARINA and ANCHOR trials. *Am J Ophthalmol*. 2010; 149:939–946. [PubMed: 20378094]
  5. Mokwa NF, Ristau T, Keane PA, et al. Grading of age-related macular degeneration: comparison between color fundus photography, fluorescein angiography, and spectral domain optical coherence tomography. *J Ophthalmol*. Epub. 2013 May 8.
  6. Coscas F, Coscas G, Querques G, et al. En face enhanced depth imaging optical coherence tomography of fibrovascular pigment epithelium detachment. *Invest Ophthalmol Vis Sci*. 2012; 53(7):4147–4151. [PubMed: 22661465]
  7. Giovannini A, Amato GP, Mariotti C, et al. OCT imaging of choroidal neovascularization and its role in the determination of patients' eligibility for surgery. *British Journal of Ophthalmology*. 1999; 83(4):438–442. [PubMed: 10434866]
  8. Watzke RC, Klein ML, Hiner CJ, et al. A comparison of stereoscopic fluorescein angiography with indocyanine green video angiography in age-related macular degeneration. *Ophthalmology*. 2000; 107:1601–1606. [PubMed: 10919917]
  9. Jia Y, Tan O, Tokayer J, et al. Split-spectrum amplitude decorrelation angiography with optical coherence tomography. *Opt Express*. 2012; 20:4710–4725. [PubMed: 22418228]
  10. Gao SS, Liu G, Huang D, Jia Y. Optimization of the split-spectrum amplitude-decorrelation angiography algorithm on a spectral optical coherence tomography system. *Optics Letters*. 2015; 40(10):2305–2308. [PubMed: 26393725]
  11. Jia Y, Bailey ST, Hwang TS, et al. Quantitative optical coherence tomography angiography of vascular abnormalities in the living human eye. *Proc Natl Acad Sci U S A*. 2015; 112(18):E2395–E2402. [PubMed: 25897021]
  12. Spaide RF, Klancnik JM, Cooney MJ. Retinal vascular layers imaged by fluorescein angiography and optical coherence tomography angiography. *JAMA Ophthalmol*. 2015; 133(1):45–50. [PubMed: 25317632]
  13. De Carlo TE, Bonini Filho MA, Chin AT, et al. Spectral-domain optical coherence tomography angiography of choroidal neovascularization. *Ophthalmology*. 2015; 122(6):1228–1238. [PubMed: 25795476]
  14. Jia Y, Bailey ST, Wilson DJ, et al. Quantitative optical coherence tomography angiography of choroidal neovascularization in age-related macular degeneration. *Ophthalmology*. 2014; 121(7):1435–1444. [PubMed: 24679442]
  15. Kraus MF, Liu JJ, Schottenhamml J, et al. Quantitative 3D-OCT motion correction with tilt and illumination correction, robust similarity measure and regularization. *Biomed Opt Express*. 2014; 5:2591–2613. [PubMed: 25136488]
  16. Grossniklaus HE, Green WR. Choroidal neovascularization. *Am J Ophthalmol*. 2004 Mar; 137(3):496–503. [PubMed: 15013874]
  17. Sarks SH. Ageing and degeneration in the macular region: a clinic-pathological study. *Br J Ophthalmol*. 1976; 60(5):324–341. [PubMed: 952802]
  18. Miller H, Miller B, Ryan SJ. Newly-formed subretinal vessels. Fine structure and fluorescein leakage. *Invest Ophthalmol Vis Sci*. 1986; 27(2):204–213. [PubMed: 2417982]
  19. Gass JDM. Serous retinal pigment epithelial detachment with a notch. *Retina*. 1984; 4(4):205–220. [PubMed: 6085179]
  20. Bressler NM, Bressler SB, Seddon JM, et al. Clinical characteristics of drusen in patients with exudative versus non-exudative age-related macular degeneration. *Retina*. 1988; 8(2):109–114. [PubMed: 3420311]

21. Guyer DR, Fine SL, Maguire MG, et al. Subfoveal choroidal neovascular membranes in age-related macular degeneration: visual prognosis in eyes with relatively good initial visual acuity. *Arch Ophthalmol*. 1986; 104:702–705. [PubMed: 2423062]
22. Meyer CH, Holz FG. Preclinical aspects of anti-VEGF agents for the treatment of wet AMD: ranibizumab and bevacizumab. *Eye (Lond)*. 2011; 25:661–672. [PubMed: 21455242]
23. Engelbert M, Zweifel SA, Freund BK. Long-term follow-up for type 1 (subretinal pigment epithelium) neovascularization using a modified “treat and extend” dosing regimen of intravitreal antivascular endothelial growth factor therapy. *Retina*. 2010 Oct 30.(9):1368–1375. [PubMed: 20517175]

### Summary Statement

Thirty-two eyes with non-neovascular age-related macular degeneration with high-risk characteristics were screened with optical coherence tomography (OCT) angiography. OCT angiography detected two cases of type 1 CNV. In both cases, fluorescein angiography revealed no leakage and no fluid was present on OCT. Optical coherence tomography angiography has the potential to detect choroidal neovascularization without exudation.

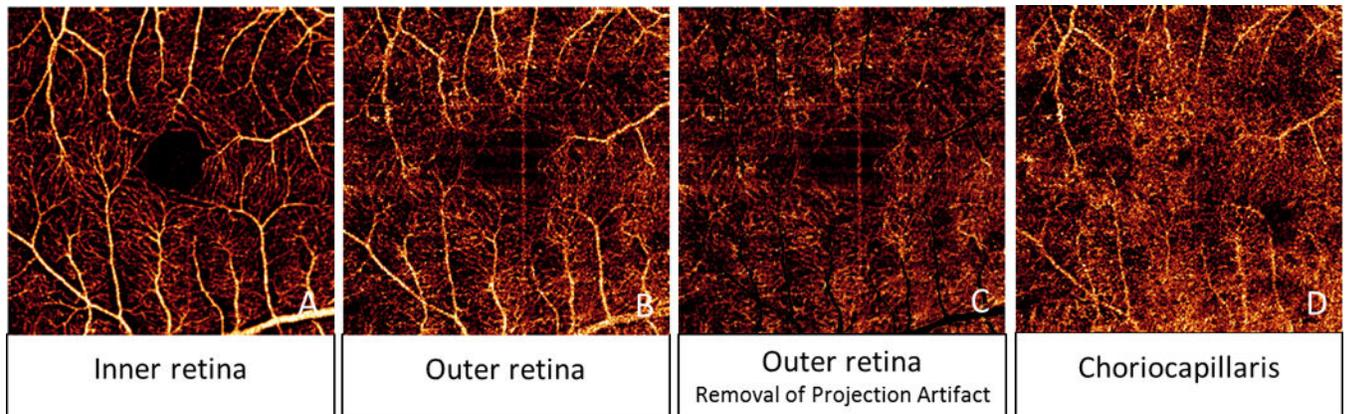

**Figure 1.**

An example of high risk AMD without CNV. (A) Inner retinal OCT angiogram (*en face*).

(B) Outer retinal/sub-RPE OCT angiogram. (C) Outer retinal/sub-RPE OCT angiogram with suppression of inner retinal vessel projection artifact by an automated computer algorithm.

D, Choriocapillaris OCT angiogram.

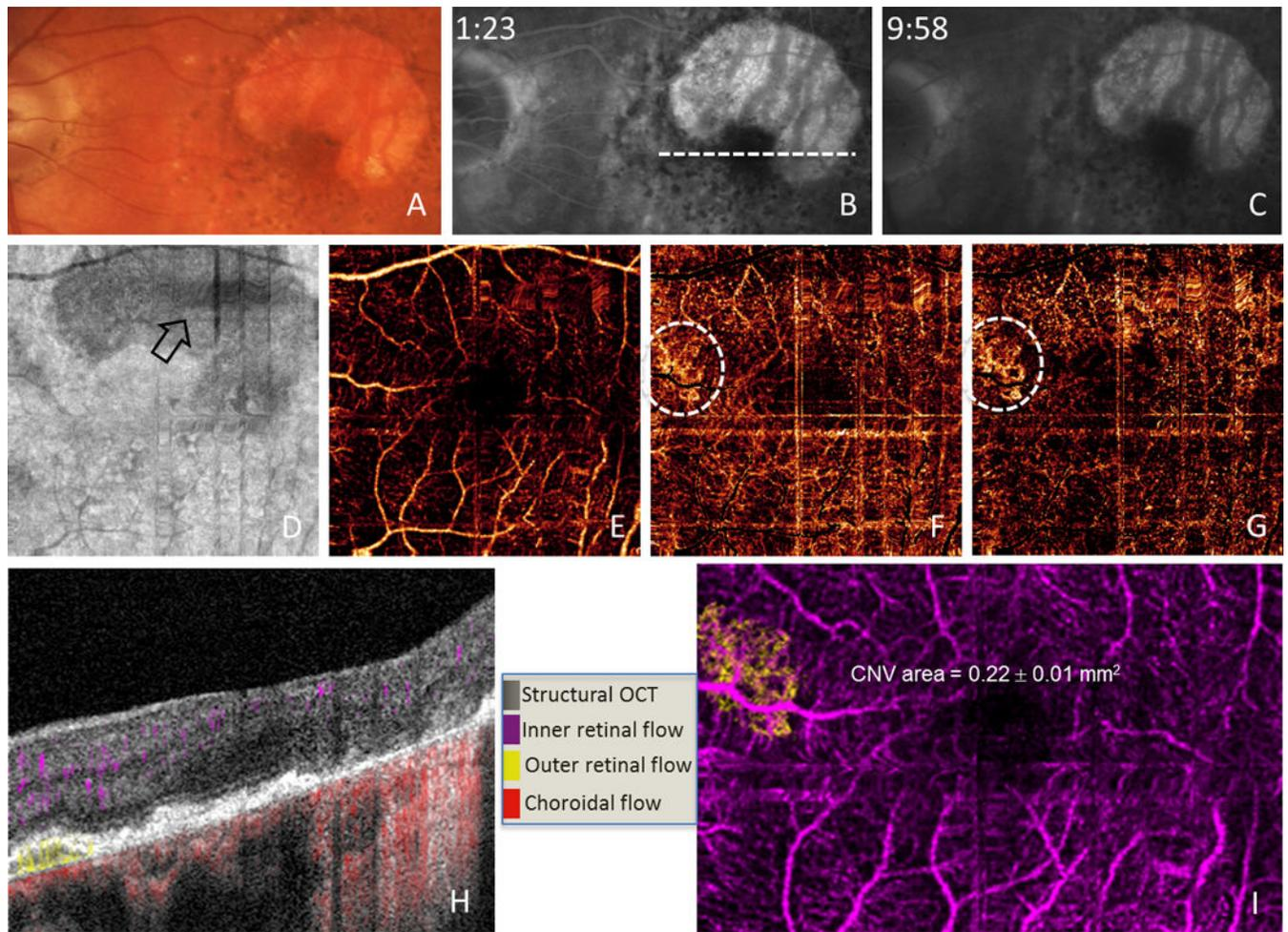

**Figure 2.**

Case 1 of nonexudative CNV (left eye). (A) Color photograph. (B,C) Early and late phase fluorescein angiograms showing scattered staining of drusen and window defect in area of RPE atrophy but no dye leakage. (D) *En face* structural OCT of the RPE slab highlighting area of geographic atrophy (Arrow). (E) Inner retinal OCT angiogram. (F) Outer retinal OCT angiogram with CNV (white circle). (G) Outer retinal/sub-RPE OCT angiogram with suppressed projection artifact. (G) Choriocapillaris OCT angiogram with CNV (white circle). (H) Color-coded cross-sectional OCT angiogram (position indicated by white line on B) demonstrating type I CNV (yellow). (I) Color composite *en face* OCT angiogram of retinal vessels (purple) and CNV (yellow). The numbers showed the mean  $\pm$  standard deviation of the CNV area.



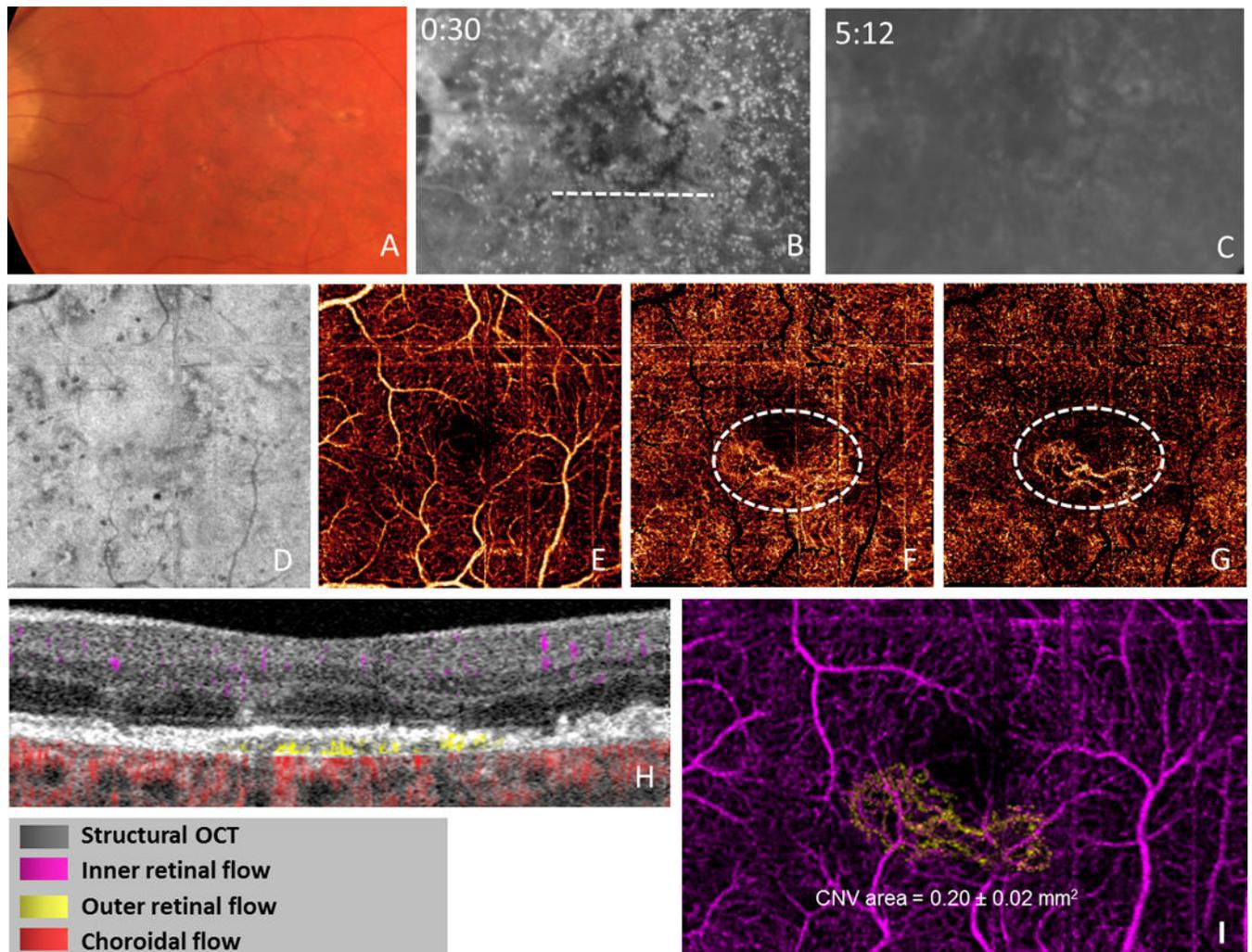

**Figure 3.** Case 2 of nonexudative CNV (left eye). (A) Color photograph. (B,C) Early and late phase fluorescein angiograms showing scattered staining of drusen but no dye leakage. (D) *En face* structural OCT of the RPE slab. (E) Inner retinal OCT angiogram. (F) Outer retinal OCT angiogram with suppressed projection artifact with CNV (white circle). (G) Choriocapillaris OCT angiogram with CNV (white circle). (H) Color-coded cross-sectional OCT angiogram (position indicated by white line on B) demonstrating type I CNV (yellow). (I) Color composite *en face* OCT angiogram of retinal vessels (purple) and CNV (yellow). The numbers showed the mean  $\pm$  standard deviation of the CNV area.



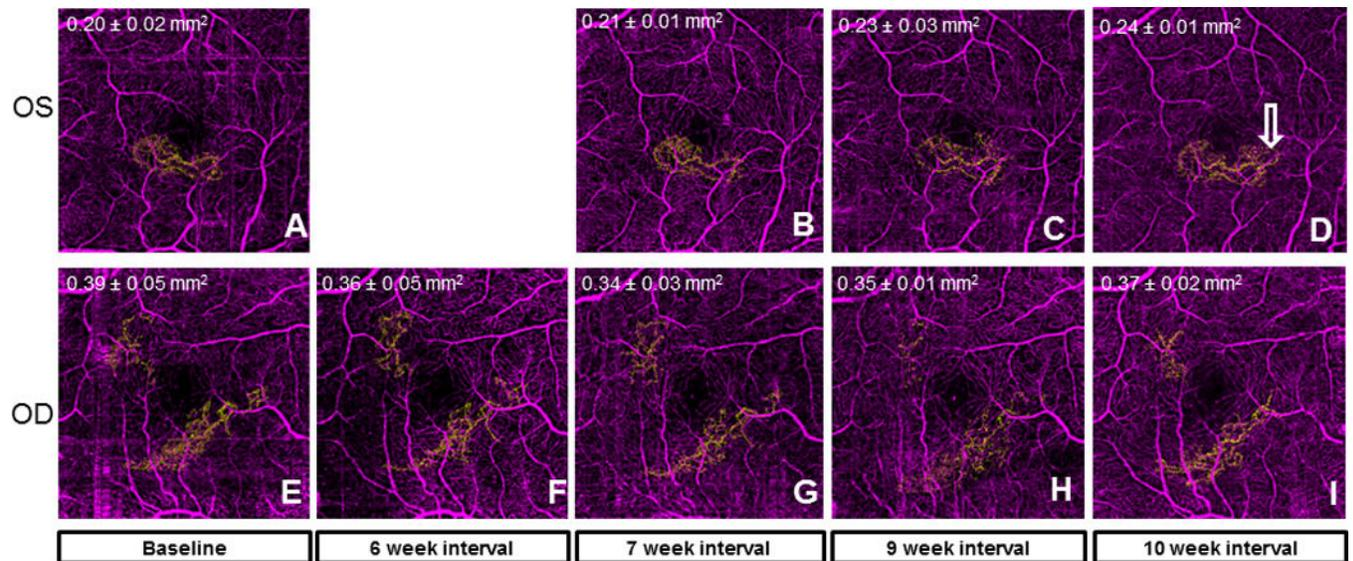

**Figure 4.**

Serial composite color *en face* OCT angiograms of Case 2 over 8 months. The time intervals refer to time between treatments of the right eye and imaging of both eyes. (A–D) Nonexudative CNV (yellow) in the left eye was not treated. Growth of a peripheral CNV branch was evident (arrow). The left eye was not scanned on 11/20/2014. (E–I) Right eye had exudative CNV treated with intravitreal bevacizumab. Some peripheral CNV branches diminished over time. The numbers showed the mean ± standard deviation of the CNV area.